RESEARCH

Open Access

Breast cancer risk in papilloma patients: Osteopontin splice variants indicate prognosis



Piotr Ziółkowski^{1*}, Marta Woźniak¹, Ahmad Mansour², Yu An³ and Georg F. Weber^{4*}

Abstract

Background: Papillomas of the breast pose challenges for treatment decisions as their risk for transformation to breast cancer is low but not negligible. To spare low-risk patients the burden of substantial treatment side effects, prognostic indicators are needed for cancerous progression. The secreted metastasis mediator Osteopontin (OPN) is a marker for breast cancer aggressiveness, and its variants are prognosticators for transformation in diverse premalignant breast lesions. Here, we test whether the presence of OPN-c or OPN-exon-4 in papillomatous lesions may reflect progression risk.

Methods: By immunohistochemistry, we analyze OPN-c and OPN-exon-4 in papillomas from 114 women as well as correlations between staining and progression. In departure from prior spliced OPN biomarker publications, we utilize novel monoclonal antibodies.

Results: Fewer than 5% of OPN-c pathology score 0–1 (intensity) versus almost 18% of score 2–3 experienced cancer in follow-up. Nine of 12 women, who progressed, had pathology scores of 2–3 for OPN-c intensity at the time of initial diagnosis, and none had a score of 0. When developing a combined risk score from intensity plus percent positivity for OPN-c, the progression risk for patients with low score was 3.2%, for intermediate score was 5.7%, and for high score was 18.8%. Papillomas in patients, who were later diagnosed with cancer in the contralateral breast, displayed stronger staining positivity than non-progressors.

Conclusion: OPN splice variant immunohistochemistry on biopsies of breast papillomas will allow counseling of the patients on their risk to develop breast cancer at a later time.

Keywords: Breast papilloma, Tumor progression marker, Immunohistochemistry, Breast cancer, Osteopontin

Introduction

Among benign breast biopsies, papillomas account for about 5% of the cases [1, 2]. Morphologically, these papillary lesions of the breast are characterized by the presence of arborizing fibrovascular cores derived from the wall of the ducts, which are often distended by the lesions. The fibrovascular cores are, in turn, lined by layers of epithelial cells, with or without a complete layer of

*Correspondence: ziolkows@interia.pl; georg.weber@uc.edu

¹ Department of Pathology, Wroclaw Medical University, Wroclaw, Poland

⁴ College of Pharmacy, University of Cincinnati, 3225 Eden Avenue,

Cincinnati, OH 45267-0004, USA

intervening myoepithelial cells [3]. Although criteria to distinguish papillomas from papillary carcinomas have long been described in the literature [4], on core needle biopsy, a differentiation between papilloma and papillary ductal carcinoma in situ may be difficult [2].

Fragments of a benign papilloma in a breast biopsy are considered a lesion of uncertain malignant potential (B3 in the European classification), and excision is mostly recommended [5], although its necessity has been subject to debate [6–8]. A single papilloma imparts a cancer risk similar to conventional proliferative fibrocystic change. It has been approximated at 2–6% above papilloma-free women [1, 9]. Multiple papillomas constitute a proliferative breast disease subset having unique



© The Author(s) 2022. **Open Access** This article is licensed under a Creative Commons Attribution 4.0 International License, which permits use, sharing, adaptation, distribution and reproduction in any medium or format, as long as you give appropriate credit to the original author(s) and the source, provide a link to the Creative Commons licence, and indicate if changes were made. The images or other third party material in this article are included in the article's Creative Commons licence, unless indicated otherwise in a credit line to the material. If material is not included in the article's Creative Commons licence and your intended use is not permitted by statutory regulation or exceeds the permitted use, you will need to obtain permission directly from the copyright holder. To view a copy of this licence, visit http://creativecommons.org/licenses/by/4.0/. The Creative Commons Public Domain Dedication waiver (http://creativecommons.org/publicdomain/zero/1.0/) applies to the data made available in this article, unless otherwise stated in a credit line to the data.

Full list of author information is available at the end of the article

clinical and biologic behavior [1] and encompassing an increased likelihood for transformation [10]. A major concern in the management of breast papilloma is the carcinoma upgrade rate consecutive to biopsy, which various sources have estimated in the range of 7–25% [11, 12], as well as the associated predictive factors [13, 14]. A molecular diagnostic that informs the patient whether she is at high or low risk for developing breast cancer from a current papilloma can substantially facilitate the decision on follow-up treatment.

The cytokine Osteopontin (OPN, SPP1) constitutes the most abundantly secreted phosphoprotein in breast cancer, which also supports invasive behavior. The gene product is subject to alternative splicing selectively in cancer, which deletes exon 4 (to generate Osteopontin-c) from the unspliced form (called Osteopontin-a); Osteopontin-b (lacking exon 5) is absent from healthy and transformed breast tissue. In a prior meta-analysis, we reported that pan-Osteopontin (no discrimination among splice forms) is correlated with premalignant progression in breast and other transformations [15, 16]. In a histopathology investigation of various premalignant lesions, we have more recently shown that a combination of Osteopontin-c and Osteopontin exon 4 can serve as an effective predictor for transformation risk and later death [17]. Here, we focus selectively on papillomatous growths, and we utilize monoclonal antibodies for the immunohistochemistry.

Materials and methods

Patients

This study investigated biopsies from a total of 114 women with premalignant breast lesions and followup information over 5–11 years, comprising 49 patients from Wroclaw, Poland, and 65 patients from Cincinnati, USA. In addition, 7 tissues from Wroclaw were stained but either had no follow-up information or encountered death from other causes and were therefore excluded from evaluation. These cases comprise all papillomas with the necessary follow-up information that were accessible to the authors from both study sites. To assure uniformity of the analysis, the tissues were stained and read by two pathologists in the same institute, and the initial diagnoses were confirmed by them. All the evaluations were made based on international standards and classifications (specifically, College of American Pathologists [CAP] for USA and the standards of the Polish Society for Pathologists, which were also based on CAP outlines). The research project was approved by the ethics committees at Wroclaw Medical University, Poland, and at the University of Cincinnati, USA.

Immunohistochemistry

Previous immunohistochemistry studies of Osteopontinc, reported by us and others [17-23], were conducted with the polyclonal chicken IgY that had been generated by us and made available to other researchers through Gallus Immunotech, later Exalpha Biologicals. The polyclonal rabbit antibody LF161 (obtained from Larry Fisher, NIH) served as a marker for Osteopontin exon 4. Here, we use monoclonal antibodies. Exon 4 is recognized by the mouse monoclonal antibody MAB193P (obtained from BBI Solutions). Using the immunizing peptide ac-SEEKQ|NAVS (the vertical line marks the Osteopontin-c splice junction) coupled to KLH via a C-terminal cysteine, we generated 3 clones of rabbit monoclonal anti-Osteopontin-c. All of the monoclonal antibodies displayed strong and selective reactivity with their target antigen, and they showed neutralizing activity in soft agar colony formation. Dissimilar to the polyclonal antibodies, the monoclonal OPN-c stain located predominantly to the cytoplasm, while the exon 4 stain was nuclear and cytoplasmic (Fig. 1).

For each antibody, formalin-fixed and paraffin-embedded biopsy specimens from papillomatous lesions were cut on a microtome. The antibodies used in this study, after blocking endogenous peroxidase for 10 min with DAKO Peroxidase Blocking Solution and non-specific proteins for 15 min with DAKO Protein-Block Serum-Free, were monoclonal anti-OPN-c rabbit Ig clone F2 (Georg F. Weber recognizes the Osteopontin-c splice junction), and murine monoclonal anti-OPN-exon-4 Ig

Fig. 1 Anti-OPNc monoclonal antibody validation. **A** Solid-phase ELISA for antibody-binding to GST-Osteopontin splice variants. B2, F1, and F2 are individual clones of the rabbit monoclonal antibodies to OPN-c. The antibody ahOPNc is the polyclonal chicken antibody to OPN splice variant-c. The antibody MAB193P recognizes exon 4. The y-axis indicates absorbance. The antibodies were tested for binding to OPN-a (left panel), OPN-b (middle panel), or OPN-c (right panel). **B** The antibodies utilized in **A**) were tested in further solid-phase ELISA binding to the distinct splice variants of GST-Osteopontin. **C** Antibody neutralization of soft agar colony formation. Stably transfected MCF-7 OPN-c cells were plated in soft agar under standard conditions [31]. On day 0, 2 µg of antibody (clone B2) was added per plate and 0.6 µg every other day with medium (the control received only medium). The clone sizes were measured on day 11 as relative units [32]. The y-axis is displayed on logarithmic scale. The error bars are mean \pm sem. The difference is significant according to the *t* test (*p* = 0.004). The other antibodies gave similar results (not shown). **D** Antibody validation in immunohistochemistry of breast cancers. The upper panel of slides is stained with anti-OPN-exon-4 antibody MAB193P (5× and 20× magnification, followed by a zoomed-in 20×), while the lower panel slides are probed with anti-OPN-c antibody clone F2 (5× and 20× magnification, followed by a zoomed-in 20×)

⁽See figure on next page.)

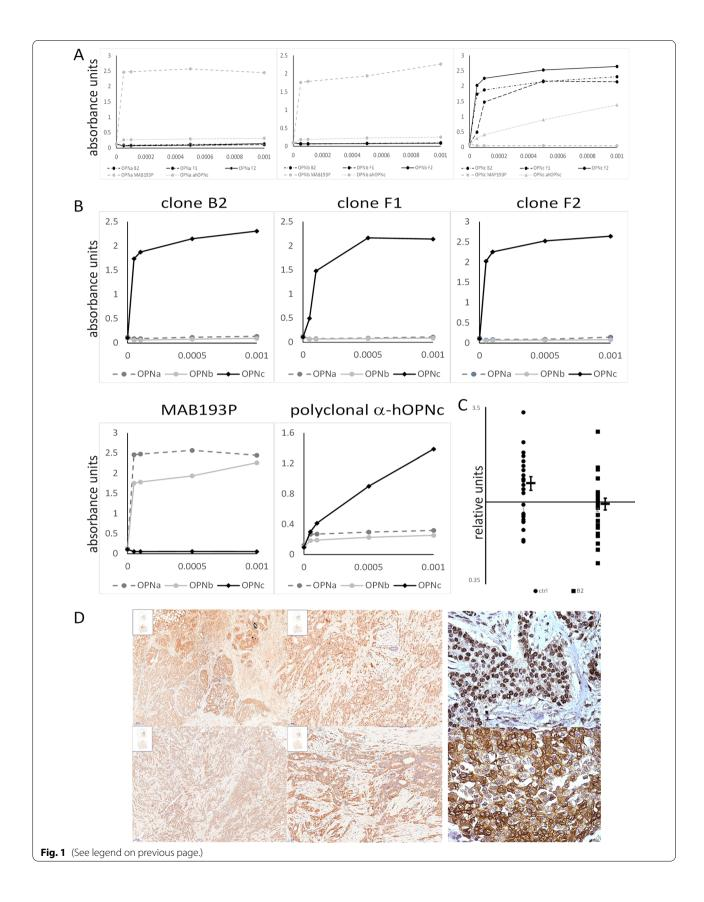

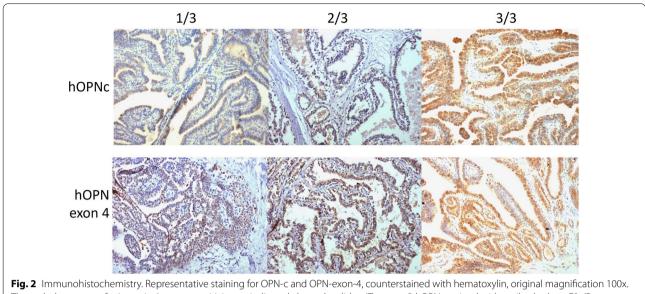

Fig. 2 Immunohistochemistry. Representative staining for OPN-c and OPN-exon-4, counterstained with hematoxylin, original magnification 100x. The pathology scores for intensity/percent positivity are indicated above the slides. (Top panel) hOPNc stained with antibody clone F2. (Bottom panel) hOPN-exon-4 stained with MAB193P

MAB193P (BBI Solutions recognizes OPN-a and OPN-b, but in the breast is indicative of OPN-a because OPN-b is absent). The primary antibodies were applied at 1.25 μ g/ ml (F2) or 2.2 μ /ml (MAB193P) dilution for 30 min followed by DAKO EnVision+System HRP-labeled polymer for 30 min. Color development was achieved with DAB+chromogen from DAKO for 5 min and consecutive counterstaining with hematoxylin for 1 min. For each antibody, the tissues were scored according to staining intensity (0, 1, 2, or 3) and percent positivity (0, 1, 2, or 3). In addition to analyzing the indicators in their original scale, we dichotomized the immunohistochemical biomarkers into low (0-1) or high (2-3). We have previously found this dichotomizing to strengthen the power of the analysis. Further, it enables the development of a clear-cut risk score [17, 20]. In those predecessor studies, a cutoff between 0 and 1 was found to place many low-risk patients into the high group, whereas a cutoff between 2 and 3 would have missed a non-trivial portion of patients, who later developed cancer. All microscopic slides were independently evaluated by two pathologists, and in the rare cases of discrepant initial scores, a final score was agreed on after discussion.

Statistics

The pathology scores assess staining intensity and percent positivity. The predictors were each categorical (pathology scores 0-3) or dichotomized (pathology scores low versus high). Statistical analysis was done with the t test and calculation of odds ratios with confidence intervals.

Results

Patient characteristics

The papillary breast lesions encompass a spectrum of masses, which present as fronds attached to the inner mammary duct wall by a fibrovascular core with both epithelial and myoepithelial cells; although not malignant,

Table 1 Patient characteristics

	n	Cincinnati	Wroclaw	Age (Cin)	Age (Wroc) mean \pm std	Progression years (range)	Follow-up years (range)
Progression	12	4	8	Unknown	63.6±13.1	0.83-11	-
Contralateral cancer	6	6	0	Unknown	-	4.92-10.92	-
No malignancy of the breast	96	55	41	Unknown	58.0 ± 12.4	-	5.0-10.9

Archival breast specimens were obtained from the Universities of Cincinnati and Wroclaw. All patients belonged to three groups, those who remained cancer free, those whose lesions progressed to breast cancer, and (from the Cincinnati contingent) those who later were diagnosed with cancer in the contralateral breast. Age information was available from the Wroclaw patients. n = total number of samples, std = standard deviation. The follow-up for patients, who developed cancer, was until the time of diagnosis

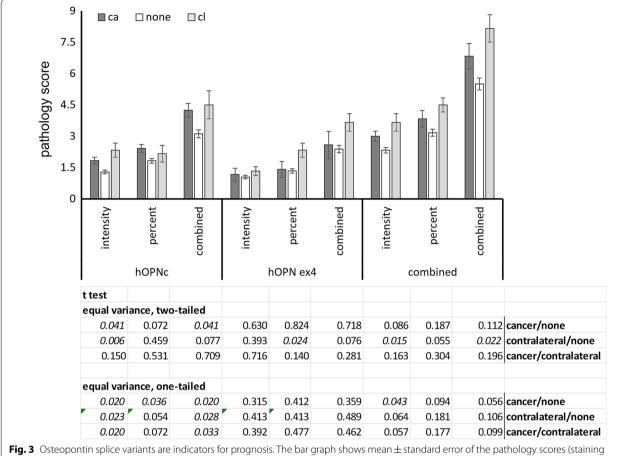

intensity, percent positivity, additive score) for OPN-c (antibody F2), OPN-exon-4 (antibody MAB193P), evaluation of both combined together. The additive scores were obtained by adding their component scores (intensity plus percent positivity). ca = cancer developed, none = no progression, cl = later diagnosis of cancer in the contralateral breast. The bottom panel shows the p-values for two-tailed and one-tailed t tests (assuming elevation in the progressors) for comparisons among the patient groups. Values below 0.05 are displayed in italics

papillary disease is associated with a risk of progression to invasive breast cancer [1, 24, 25]. From the patients seen at the two locations involved, 114 paraffin blocks and follow-up information were available (Table 1). These women grouped into those who did not experience cancer over at least 5 years, those who progressed to cancerous lesions in the same breast (12 patients or 10.5%, slightly higher than most literature estimates for progression risk), and those who later encountered cancer in the contralateral breast (6 patients or 5.3%).

Immunohistochemistry

All lesions had two sections prepared for staining with monoclonal antibodies to either OPN-c or OPN-exon-4 (Fig. 2). The signal for Osteopontin-c was cytoplasmic, whereas Osteopontin exon 4 stained both cytoplasm and nucleus. In each case, only the papillomatous lesion was scored for intensity and percent positivity.

Prognosis

The pathology scores covered a range, with none of the patients who later experienced cancer in either breast having intensity or percent positivity of 0. The OPN-c intensity scores were significantly higher in women who experienced cancer at a later time than in women who remained free of progression. This was the case for a two-tailed t test (assuming equal variance) (p=0.041) and for a one-tailed *t* test assuming that in progression the direction of change is an increase in the pathology score (p=0.020). The exon 4 staining contributed very little, with the staining intensity not differing significantly among the patient groups. Only the percent positivity was marginally significantly elevated (p=0.024, two-tailed t test, but not significant in the one-tailed t test) for patients with later cancer in the other breast (Fig. 3).

Previously [17], we found it helpful to develop a risk score, in which we added the pathology scores for

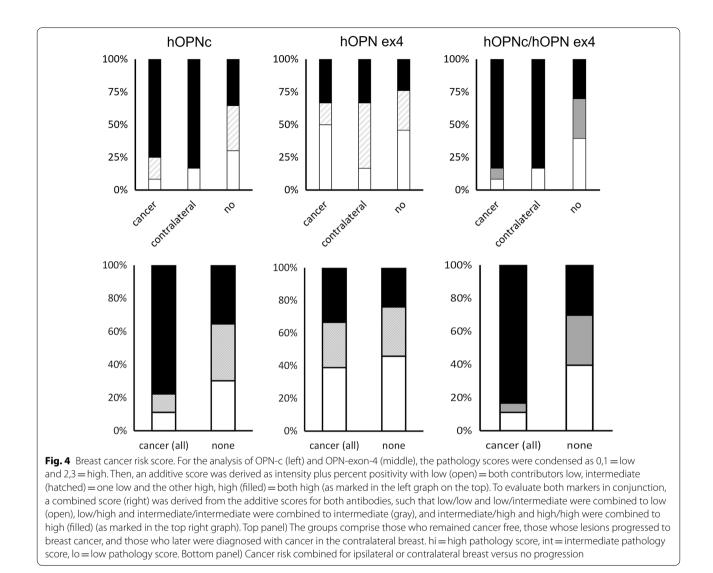

intensity and percent positivity followed by ranking into low, intermediate, or high for each marker. We could then generate a combined score for several markers (specifically OPN-c and OPN-exon-4) using the analogous process of addition followed by categorization. About 75% of women who later developed cancer in the same breast had high OPN-c staining at the time of papilloma biopsy; for later cancer in the other breast this percentage was over 80. OPN-exon-4 immunohistochemistry was only marginally discriminating for cancer in the same breast, but may have a substantially reduced fraction of low-risk scores when cancer is later experienced in the contralateral breast (Fig. 4, for various cutoffs, see Additional file 1: Figure S1). For low, intermediate, or high additive OPN-c pathology scores, the cancer risk increased 3.2%, 5.7%, 18.8% for the same breast and 3%, 0%, 10% for the contralateral breast. A risk progression was less clear for the staining with anti-OPN-exon-4 antibody or when merging the two markers into a combined risk score (Table 2). The relative risk for progression in the ipsilateral (RR 4.043, CI 95% 1.159–14.109) or contralateral (RR 7.143, CI 95% 0.866–58.946) breast was significantly elevated in the high versus low comparison for OPN-c intensity (Table 3; the relative risk by pathology score is shown in Additional file 1: Table S1). The overall incidence of progression for papilloma is about 10.5% (and for cancer in the other breast about 5.3%).

In multi-year follow-up, patients with mammary papilloma have sometimes displayed cancerous lesions in the contralateral breast [10]. In this study, highly staining lesions were predictors for contralateral breast malignancy (Fig. 4, Table 2), although over a longer followup (8 ± 2 years, mean \pm range). This may suggest that there are genetic factors, which predispose to elevated

	hOPNc additiv	/e	hOPNex4 add	itive		both combine	ed
	% progr	n	% progr	n		% progr	n
A							
Low	3.2	31	11.8	51	L/L, L/I	0.0	39
Intermediate	5.7	35	5.9	34	L/H, I/I	21.1	38
High	18.8	48	13.8	29	I/H, H/H	10.8	37
All	10.5	114	10.5	114	All	10.5	114
В							
Low	3	31	2	51	L/L, L/I	3	39
Intermediate	0	35	9	34	L/H, I/I	3	38
High	10	48	7	29	I/H, H/H	11	37
All	5	114	5	114	All	5	114

Table 2 Prognosis for cancer by breast

The pathology scores were condensed to 0,1 = low and 2,3 = high. Then, an additive score was derived as intensity plus percent positivity with low = both components low, intermediate = one low and the other high, high = both high. hOPNc additive = additive score for staining with anti-OPNc antibody F2, hOPNex4 additive = additive score for staining with anti-exon 4 antibody MAP193P. A combined score was derived from the additive scores for both antibodies, such that low/ low and low/intermediate were combined to low, low/high and intermediate/intermediate/intermediate were combined to high. % progr. Indicates the proportion of patients (in percent), who experienced cancer; the adjacent column (*n*) indicates the proportion of patients in the group. The bottom row is reflective of the total number of patients under study. A Progression in the ipsilateral breast. **B** Later cancer in the contralateral breast

Osteopontin splice variant expression. The resulting abundance of Osteopontin variants increases the progression risk, when early transformed lesions occur in either breast.

Discussion

A recent review states: "When cancer is detected at the earliest stages, treatment is more effective and survival drastically improves. Yet ~ 50% of cancers are still only detected at an advanced stage. (...) [One] challenge is to build a greater understanding of the biology and behavior of early disease. This will help identify ways to distinguish between consequential, aggressive lesions and inconsequential lesions that will not cause harm" [26]. The presence of Osteopontin splice variants can differentiate early lesions in this manner. In the present study, we have identified the Osteopontin splice variant-c as a prognostic indicator for ensuing invasive disease following papillomatous growths in the breast. Distinguishing high-risk patients from low-risk patients will improve the prognosis of the former group (through early decisive intervention) and spare unnecessary treatment for the latter group (through watchful waiting).

The association of Osteopontin with cancer progression has been reported in the literature for decades. However, the complexity of the molecule has precluded its development as a diagnostic. The protein is subject to phosphorylation and glycosylation, calcium, and heparin binding, as well as cleavage by various proteases. In ELISA setups, this malleability has previously caused inconsistencies in the readouts [27]. The focus on alternatively spliced forms of the cytokine has multiple advantages, including the lack of posttranslational modifications in proximity to the splice sites and the absence of splice variants from untransformed tissues.

Seemingly discordant with prior findings in other premalignant breast lesions [17], OPN-exon-4 did not substantively contribute to the assessment of progression risk in the same breast. This raised the question whether the lack of exon 4 contribution to the risk score is a characteristic of the papillomatous lesions, reflects a difference between the previously used polyclonal antibodies and the monoclonals applied here, is an indication of limited power (as only 114 papilloma cases were available for investigation), or has other explanations. The predecessor analysis of 434 cases (covering no lesion, usual ductal hyperplasia, radial scar, atypical ductal hyperplasia, papillomatosis, lobular carcinoma in situ, ductal carcinoma in situ) included 69 progressions by other lesions, but had no progression among the 6 papillomas covered in the study. In that report, the inclusion of exon 4 considerably improved the prognostication of future deaths but contributed only marginally to the prognostication of progression to cancer (which could mostly be based on Osteopontin-c). Whereas the expression of Osteopontin in mammary tissue is estrogen-inducible, splicing of its RNA message is absent from healthy breasts. The data from the available studies suggest that the form OPN-c is the dominant indicator for progression by premalignant lesions. While it is itself sufficient to assess progression risk, there may be benefit in combining OPN-c with other markers that can provide additional information, such as estrogen receptor [28], HER-2 [29], or OPN-exon-4.

Сомратіson H/L H/L H/L H/L H/L (1+H)/L H/I (1+H)/L H/I H/I						least clear contraction	(
Comparison nsity H/L tivity H/L titive (1+H)/L nsity H/L h/L H/L nsity H/L h/L H/L						Contralate	191					
ivity H/L tive (1+H)/L h/H/L h/L h/L h/L tive (1+H)/L h/L h/L h/L h/L h/L h/L h/L h/L h/L h	Relative Risk	CI (95%)		<i>p</i> value Fisher	p value χ^2		Comparison	Relative risk	CI (95%)		<i>p</i> value Fisher	p value χ^2
НЛ НЛ НЛ НЛ НЛ НЛ НЛ НЛ НЛ НЛ НЛ НЛ						OPN-c						
НЛ НЛ НЛ НЛ НЛ НЛ НЛ НЛ НЛ НЛ	43	1.159 1	14.109	0.027	0.016	Inten- sity	H/L	7.143	0.866	58.946	0.079	0.031
нл HЛ HЛ HЛ HЛ HЛ HЛ HЛ HЛ HЛ HЛ HЛ HЛ HЛ		0.651 3	35.970	0.101	0.008	Positiv- ity	H/L	1.000	0.193	5.190	1.000	1.000
НЛ НЛ НЛ НЛ НЛ НЛ НЛ НЛ	31	0.571 3	31.366	0.173	0.111	Addi- tive	1/(H + I)	2.083	0.254	17.087	0.668	0.480
НЛ НЛ НЛ НЛ НЛ НЛ		0.846 1	15.863	0.099	0.055		ΗЛ	(0.128)			0.058	0.033
нл НЛ НЛ НЛ НЛ НЛ						OPN ex4						
НЛ Н/Н +1) Н/Н (I+H)/Г		0.556	4.743	0.507	0.375	Inten- sity	H/L	1.200	0.232	6.205	1.000	0.828
НЛ (I+H)/L HЛ		0.260	2.274	0.763	0.634	Positiv- ity	H/L	4.808	0.582	39.703	0.205	0.102
H/I H/I H/I		0.297	2.504	1.000	0.785	Addi- tive	1/(H + I)	3.947	0.478	32.597	0.225	0.163
H/I H/I		0.456 1	11.569	0.402	0.297		Η/I	0.853	0.154	4.228	1.000	0.855
H/I (I+H)/L						Combined	_					
H/I	82)			0.003	0.003	Inten- sity	(I+H)/T	3.644	0.441	30.080	0.397	0.192
		0.167	2.771	0.719	0.580		НЛ	1.956	0.036	10.603	0.593	0.434
Positivity (I + H)/L (0.136)	36)			0.118	0.580	Positiv- ity	(I+H)/T	(0.073)			0.595	0.434
H/I 0.689		0.224	2.119	0.754	0.511		НЛ	1.278	0.274	5.959	1.000	0.755
The relative risk for progression was calculated for the ipsilateral (left block) or contralateral (right block) breast. The pathology scores were condensed to $0,1 = low$ (L) and 2,3 = high (H). Then, an additive score was derived as intensity plus percent positivity with low = both components low, intermediate () = one low and the other high, high = both high, hOPNc additive = additive score for staining with anti-OPNc antibody F2, hOPNex4 additive = additive score for staining with anti-OPNc antibody MAP193P. A combined score was derived from the additive scores for both antibodies, such that low/low and low/intermediate were combined to low, low/high and intermediate were combined to low, low/high and intermediate were combined to low, low/high and intermediate were combined to intermediate, and intermediate, and intermediate/high and high/high are combined to high. Cl (95%) = 95% confidence interval, Fisher's exact test, $c^2 = c^2$ test. Numbers in parentheses indicate the risk for the higher pathology score alone (relative risk could not be calculated because of a division by 0 error)	iculated for the ivity with low = staining with a ermediate were the risk for the	e ipsilateral (lefi = both compon- inti-exon 4 antil e combined to i higher patholc	t block) oi lents low, i body MAF intermedic igy score ĉ	r contralateral (right intermediate (<i>f</i>) = or P193P. A combined s ate, and intermediat alone (relative risk c	block) breast. The low and the score was deriv te/high and hig ould not be ca	The patholog other high, hi /ed from the a jh/high are co lculated becau	y scores were cond igh = both high. h(dditive scores for t mbined to high. C use of a division by	ensed to 0,1 = lov PPNc additive = ac toth antibodies, sr ((95%) = 95% con 0 error)	v (L) and 2,3 = dditive score fr ich that low/lr fidence interv	high (H). Th or staining ow and low al, Fisher in	en, an additive sco vith anti-OPNc anti rintermediate were dicates Fisher's exa	e was body F2, combined :t test, $c^2 = c^2$

 Table 3
 Relative risk for progression to cancer

The Cincinnati patients included 6 individuals, who later developed breast cancer in the other breast. Their Osteopontin-c levels were substantially elevated compared to later cancer-free patients (as shown in Fig. 3). For these women, the contribution from the additional exon 4 staining (mostly in terms of percent positivity) seemed to contribute more markedly to the prognosis assessment than was seen for the ipsilateral recurrences. It is reasonable to hypothesize that elevated expression of Osteopontin and its variants in papillomas may be subject to genetic predisposition, such as promoter polymorphisms [30] or interindividual heterogeneity in the splicing machinery, which impose an elevated risk on lesions that might otherwise remain benign and undetected. Therefore, women, who encounter one premalignant lesion with high Osteopontin-c and Osteopontin exon 4, will likely express these molecules in future breast lesions (located in either breast), thus rendering those growths high-risk for full transformation to breast cancer.

Some open questions remain to be addressed and will benefit from a larger, multi-center follow-up (the low incidence of breast papilloma puts strains on sample availability). While the monoclonal antibodies had been raised to the same epitopes as their polyclonal predecessors (the antibody to splice variant-c recognizes a 9-mer amino acid sequence), the subcellular preference of the staining changed. The monoclonal signal for OPN-c is clearly cytosolic, while the monoclonal exon 4 signal covers cytoplasm and nucleus. Regardless, here we show that the anti-OPN-c antibody has preserved its prognostic characteristics.

Supplementary Information

The online version contains supplementary material available at https://doi. org/10.1186/s13058-022-01561-9.

Additional file 1. Table S1: Relative risk based on pathology scores. Figure S1: Breast cancer risk scores.

Author contributions

PZ and MW retrieved the Polish cases and stained and scored all specimens. AM selected the paraffin blocks from the Cincinnati patients and reviewed the antibody validation. YA performed the biostatistics analyses. GFW conceptualized the project, identified eligible Cincinnati cases, analyzed the data, and prepared the manuscript. All authors have reviewed and approved of the final version of the manuscript.

Funding

This research was supported by the Marlene Harris-Ride Cincinnati/Pilot Program and NCI grant CA224104 to GFW.

Availability of data and materials

Data are available upon request.

Declarations

Ethics approval and consent to participate

The study was approved by the Local Ethics Committee at Wroclaw Medical University, Poland, in 2016 (no. 41/16). No consent from patients was needed. It was covered by University of Cincinnati/IRB Protocol 2021-0043 Osteopontin splice variants in premalignant breast lesions.

Competing interests

The authors declare no competing interests.

Author details

 ¹Department of Pathology, Wroclaw Medical University, Wroclaw, Poland.
 ²Department of Pathology, University of Cincinnati, Cincinnati, OH, USA.
 ³Division of Biostatistics and Bioinformatics, Department of Environmental and Public Health Sciences, Cincinnati, OH, USA.
 ⁴College of Pharmacy, University of Cincinnati, 3225 Eden Avenue, Cincinnati, OH 45267-0004, USA.

Received: 22 April 2022 Accepted: 23 September 2022 Published online: 29 September 2022

References

- Lewis JT, Hartmann LC, Vierkant RA, Maloney SD, Shane Pankratz V, Allers TM, et al. An analysis of breast cancer risk in women with single, multiple, and atypical papilloma. Am J Surg Pathol. 2006;30(6):665–72.
- Esmayil H, Abayazeed S, Hajaj M. Audit on intraductal papilloma of the breast: upgrade rate, management pitfalls, and updated guidelines in a Tertiary Health Care Center. Cureus. 2021;13(10): e18763.
- Ni YB, Tse GM. Pathological criteria and practical issues in papillary lesions of the breast—A review. Histopathology. 2016;68(1):22–32.
- Kraus FT, Neubecker RD. The differential diagnosis of papillary tumors of the breast. Cancer. 1962;15:444–55.
- Kulka J, Madaras L, Floris G, Lax SF. Papillary lesions of the breast. Virchows Arch. 2021;480:65.
- Moynihan A, Quinn EM, Smith CS, Stokes M, Kell M, Barry JM, et al. Benign breast papilloma: Is surgical excision necessary? Breast J. 2020;26(4):705–10.
- Abbassi-Rahbar S, Sack S, Larson KE, Wagner JL, Kilgore LJ, Balanoff CR, et al. Multidisciplinary review of intraductal papilloma of the breast can identify patients who may omit surgical excision. Ann Surg Oncol. 2021;28(10):5768–74.
- Lee SJ, Wahab RA, Sobel LD, Zhang B, Brown AL, Lewis K, et al. Analysis of 612 benign papillomas diagnosed at core biopsy: rate of upgrade to malignancy, factors associated with upgrade, and a proposal for selective surgical excision. AJR Am J Roentgenol. 2021;217(6):1299–311.
- Hartmann LC, Sellers TA, Frost MH, Lingle WL, Degnim AC, Ghosh K, et al. Benign breast disease and the risk of breast cancer. N Engl J Med. 2005;353(3):229–37.
- 10. Ibarra JA. Papillary lesions of the breast. Breast J. 2006;12(3):237–51.
- Kader T, Elder K, Zethoven M, Semple T, Hill P, Goode DL, et al. The genetic architecture of breast papillary lesions as a predictor of progression to carcinoma. NPJ Breast Cancer. 2020;6:9.
- Ahmadiyeh N, Stoleru MA, Raza S, Lester SC, Golshan M. Management of intraductal papillomas of the breast: an analysis of 129 cases and their outcome. Ann Surg Oncol. 2009;16(8):2264–9.
- Zhang X, Liu W, Hai T, Li F. Upgrade rate and predictive factors for breast benign intraductal papilloma diagnosed at biopsy: a metaanalysis. Ann Surg Oncol. 2021;28(13):8643–50.
- Qiu L, Mais DD, Nicolas M, Nanyes J, Kist K, Nazarullah A. Diagnosis of papillary breast lesions on core needle biopsy: upgrade rates and interobserver variability. Int J Surg Pathol. 2019;27(7):736–43.
- Weber GF, Lett GS, Haubein NC. Osteopontin is a marker for cancer aggressiveness and patient survival. Br J Cancer. 2010;103(6):861–9.
- Weber GF, Lett GS, Haubein NC. Categorical meta-analysis of Osteopontin as a clinical cancer marker. Oncol Rep. 2011;25(2):433–41.
- Walaszek K, Lower EE, Ziolkowski P, Weber GF. Breast cancer risk in premalignant lesions: osteopontin splice variants indicate prognosis. Br J Cancer. 2018;119(10):1259–66.

- Mirza M, Shaughnessy E, Hurley JK, Vanpatten KA, Pestano GA, He B, et al. Osteopontin-c is a selective marker of breast cancer. Int J Cancer. 2008;122(4):889–97.
- Zduniak K, Ziołkowski P, Ahlin C, Agrawal A, Agrawal S, Blomqvist C, et al. Nuclear osteopontin-c is a prognostic breast cancer marker. Br J Cancer. 2015;112(4):729–38.
- Zduniak K, Agrawal A, Agrawal S, Hossain MM, Ziolkowski P, Weber GF. Osteopontin splice variants are differential predictors of breast cancer treatment responses. BMC Cancer. 2016;16:441.
- Pang H, Lu H, Song H, Meng Q, Zhao Y, Liu N, et al. Prognostic values of osteopontin-c, E-cadherin and beta-catenin in breast cancer. Cancer Epidemiol. 2013;37(6):985–92.
- Zhang MX, Xu YJ, Zhu MC, Yan F. Overexpressed ostepontin-c as a potential biomarker for esophageal squamous cell carcinoma. Asian Pac J Cancer Prev. 2013;14(12):7315–9.
- Tilli TM, Thuler LC, Matos AR, Coutinho-Camillo CM, Soares FA, da Silva EA, et al. Expression analysis of osteopontin mRNA splice variants in prostate cancer and benign prostatic hyperplasia. Exp Mol Pathol. 2012;92(1):13–9.
- Sakr R, Rouzier R, Salem C, Antoine M, Chopier J, Darai E, et al. Risk of breast cancer associated with papilloma. Eur J Surg Oncol. 2008;34(12):1304–8.
- Limberg J, Kucher W, Fasano G, Hoda S, Michaels A, Marti JL. Intraductal papilloma of the breast: prevalence of malignancy and natural history under active surveillance. Ann Surg Oncol. 2021;28(11):6032–40.
- Crosby D, Bhatia S, Brindle KM, Coussens LM, Dive C, Emberton M, et al. Early detection of cancer. Science. 2022;375(6586):eaay9040.
- 27. Anborgh PH, Wilson SM, Tuck AB, Winquist E, Schmidt N, Hart R, et al. New dual monoclonal ELISA for measuring plasma osteopontin as a biomarker associated with survival in prostate cancer: clinical validation and comparison of multiple ELISAs. Clin Chem. 2009;55(5):895–903.
- Krishnamurthy S, Sneige N. Molecular and biologic markers of premalignant lesions of human breast. Adv Anat Pathol. 2002;9(3):185–97.
- 29. Stark A, Hulka BS, Joens S, Novotny D, Thor AD, Wold LE, et al. HER-2/neu amplification in benign breast disease and the risk of subsequent breast cancer. J Clin Oncol. 2000;18(2):267–74.
- Ramchandani D, Weber GF. An osteopontin promoter polymorphism is associated with aggressiveness in breast cancer. Oncol Rep. 2013;30(4):1860–8.
- He B, Mirza M, Weber GF. An osteopontin splice variant induces anchorage independence in human breast cancer cells. Oncogene. 2006;25(15):2192–202.
- Shen H, Weber GF. The osteopontin-c splice junction is important for anchorage-independent growth. Mol Carcinog. 2014;53(6):480–7.

Publisher's Note

Springer Nature remains neutral with regard to jurisdictional claims in published maps and institutional affiliations.

Ready to submit your research? Choose BMC and benefit from:

- fast, convenient online submission
- thorough peer review by experienced researchers in your field
- rapid publication on acceptance
- support for research data, including large and complex data types
- gold Open Access which fosters wider collaboration and increased citations
- maximum visibility for your research: over 100M website views per year

At BMC, research is always in progress.

Learn more biomedcentral.com/submissions

